Morphological and morphometric study of *Echinococcus* granulosus (metacestode) in Sulaimani Province/ Kurdistan Region, Iraq

Abdullah A. Hama^{1*}, Osama H. Shareef²

¹Department of Medical Laboratory, Sulaimani Polytechnic University, Sulaimani, Kurdistan Region, Iraq. ²Department of Medical Laboratory Technique, Sulaimani Polytechnic University, Halabja, Kurdistan Region, Iraq.

*Corresponding author: <u>abdullah.hama@spu.edu.iq</u>

Received January 01, 2016

Accepted | February 02, 2016

Abstract

Hydatid disease (echinococcosis) is a parasitic infection caused by the larval stage of *Echinococcus* granulosus with the global distribution. This disease is endemic in Iraq and Kurdistan Region with no strategy and long-term control plan. The strain identification of this parasite is essential to improve both monitoring and prevention of the disease. For this reason, the present on the morphological characterization of the larval stage of *Echinococcus granulosus* isolated from sheep, cattle, and human beings, was carried out in Sulaimani as an atempt to determine the polymorphism among echinococcus hooks isolated from diferent hosts. The morphometric of hooks were evaluated by (computerized morphometric) software.

A significant difference was found in the blade length and width (guard) of the hook isolated from a different intermediate host of *Echinococcus*. This finding suggested that different strains of *E. granulosus* are responsible for animal and human infection in Kurdistan-Iraq.

Key words: Echinococcus granulosus, hook, hydatid cyst, strain.

Introduction

Hydatid disease is a silent zoonotic infection caused by the larval stages of *Echinococcus granulosus* with global distribution (Mero *et al.*, 2013). Cystic echinococcus poses a significant economic and public-health concern in Iraq and Kurdistan (Hama *et al.*, 2012). Humans become infected accidentally by ingesting food or water contaminated with fecal material containing *E. granulosus* eggs passed from infected carnivores, or during handling pet or infected dogs (Eckert *et* *al.*, 2002; WHO 2006; Satoskar, *et al.*, 2009). The larval stage (metacestode) of Echinococcus can grow in various body organs, the commonest sites of infection are the liver and lungs (Markell *et al.*, 1999), whereas, the transmission of the disease from human to human and between other intermediate host are not recorded (Rood and Kelly, 2009).

The strains of *E. granulosus* were adapted with different intermediate hosts *such as* sheep, pigs, cattle, horses, camels, goats and cervid (Sánchez *et al.*, 2010).

There are ten distinct genotypes (G1-G10) based on the molecular tool (Rinaldi et al., 2008), also morphological and biochemical criteria were studied for strain identification by many researchers (Kumaratilake and Thompson, 1983), (Latif *et al.*, 2010). The strains of *E. granulosus* were adapted with different intermediate hosts such as sheep, pigs, cattle, horses, camels, goats and cervid (Sánchez *et al.*, 2010), at least, seven of these strains were infective to human (Eckert *et al.*, 2002).

The morphological and biochemical characterization were reliable methods for recognizing of *E. granulosu* strains (*Harandi et al.* 2002), identification of the strains which are responsible for human echinococcosis is a significant point for control and the means of diagnosis (Hama *et al.*, 2012).

Echinococcosis is considered a major endemic disease in Iraq and Kurdistan and its seriousness in humans and animals have been recognized by many epidemiological and biological studies (Magid, 2008, Abdullah, 2010). Although there are no adequate molecular, morphological and biochemical studies of *E. granulosis*.

The morphological and molecular characterization will open a new clue in strain identification and will be of great help in building effective control measures and predictive epidemiology (Rahimi *et al.*, 2007).

Materials and Methods

The hydatid cysts isolated from sheep (n=15) and cattle (n=5) collected from new Sulaimani abattoir, and the human liver hydatid cysts (n=6)

collected from Sulaimani scientific hospital after the surgical operation. The fluid and a germinal layer of each cyst were collected in the sterile tube individually, then transferred to laboratory directly. The cyst fluid and germinal layer were washed three times with phosphate buffer solution (PBS) (Latif *et al.*, 2010). The protoscoleces were separated using centrifugation and preserved in 10% formalin. The protoscoleces were gently crushed under cover slip in a drop of normal saline then 188 hooks from different protoscolex (125 large hooks and 63 small hooks) were measured for total, blade, width (guard) and hand.

A procedure described by Almeida *et al.*, (2015) was followed for hook mesuerment using a microscope (Olympus, UK) supported with a camera and morphometric software (Micam). Statistical analysis was carried out using one-way ANOVA, Chi-square test to determine the probability value (p-value) by using SPSS (version 17).

Results

The microscopic examination shows morphological aspects of protoscoleces and hook. There are two rows of hooks on the rostellum with a large hook intercalated by a small hook (Figure 1A), both large and small hooks vary morphologically, although all hooks possess a handle, blade, and width (Figure 1B). The result of this study confirmed morphologically there are different strains of *Echinococcus granulosus* in Kurdistan (Figure 2).

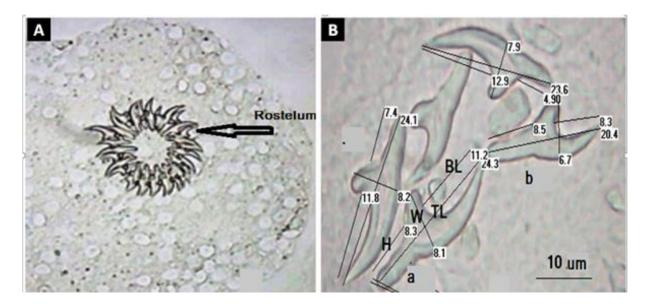

Figure 1: Photometric graph of Echinococcus granulosus metacestodes isolated from sheep. **A**) Represent rostellum of protoscoleces double row of hook 10x. **B**) Represent large and small hook of protoscoleces 40X, a= large hook, b= small hook. H=Hand, W=Width (guard), BL=Blade, TL=Total length.

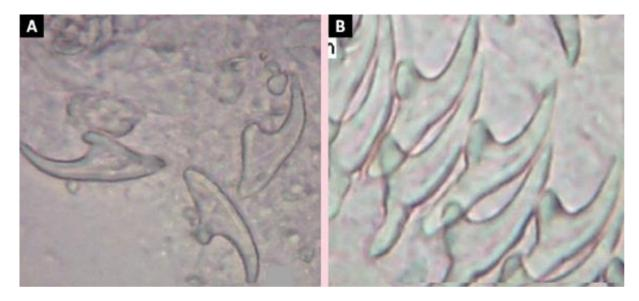

Figure 2: Photometric graph of Echinococcus granulosus metacestodes. The rostellum hooks from different intermediate hosts. **A)** Isolated from human liver cyst 40x. **B)** Isolated form sheep liver cyst 40x.

Table (1) shows the morphological structure of small hook, the mean of the total length of the small hook (TL) of human, sheep and cattle isolates were 17.6 μ m, 17.6 μ m, and 18.6 μ m respectively. The significant differences were shown in hand and width (guard) region of the hook isolated from human, sheep and cattle.

Table (2) shows morphometric of the large hook of the rostellum from the different intermediate host. The total length of large hooks of human, sheep and cattle isolated were 22.3 μ m, 22.24 μ m, and 22.17 μ m respectively, the statistically significant difference (P \leq 0.05) were recorded only in the blade region of the hook of a different source (intermediate hosts).

Intermediate host	Human	Sheep	Cattle	total	P-value
Total number of the hook (n)	20	39	4	63	
Total length (µm)	17.6±1.3	17.6±0.9	18.6±0.8	17.7±1	0.28
Blade (µm)	8.7±1.1	8.1±1	6.8±1	8.1±1	0.6
Hand (µm)	6±1.4	7±0.4	9.5±0.8	8.88±1	0.00
Width (guard) µm	5.2±0.6	6±0.7	6.4±0. 8	5.78±0.7	0.00

Table 1: The mean±SD of the total length, blade, width (guard) and hand of Small hooks.

Table 2: The mean±SD of the total length, blade, width (guard) and hand of large hooks.

Intermediate host	Human	Sheep	Cattle	Total	P-value
Total number of the hook (n)	22	67	36	125	
Total length (µm)	22.3±1	22.24±1.3	22.17±1	22.23±1.3	0.9
Blade (µm)	11.5±1.4	10.55±1.7	10.65±1.8	10.7±1.6	0.03
Hand (µm)	6.89±1	7.26±14	7/54±0.8	7.27±1	0.08
Width (guard) (µm)	6.69±1.1	6.7±0.7	7.1±0.7	6.82±0.8	0.06

Discussion

The rostellum hooks morphology and size have been used for identification of species and strain in *Echinococcus* and other cestodes by Hobbs *et al.* (1990). Many researchers have suggested that the hook shape is influenced by the host (Sweatman and Williams, 1963, Hobbs *et al.*, 1990). While the blade lengths of the large and small hook were not affected by the host, that make it more reliable aspect than hook number and total hook length for separation of different species and strains of *Echinococcus*.

This conclusion will decrease their precision as taxonomic tools (Lymbery, 1998). A similar morphological study in Peru (Almeida et al., 2009) agreed with the finding of the present study for the presence of polymorphism among rostella hooks. Similarly, Antoniou and Tselentis (1993) suggested that width (guard) of large hooks was more slender than the guard of the small hooks.

The present study has confirmed the existence of different strains of *Echinococcus granulosus* in Kurdistan-Iraq, this result agree with (Hama *et al.*, 2012) study that identified sheep and cattle strain in Kurdistan-Iraq using a molecular marker. Also, this study aimed to discriminate strains of *Echinococcus granulosus* morphologically, a result which is in agreement with the previous study in Kurdistan carried out by Hama *et al.*, (2015). The accurate diagnosis of *Echinococcus* species and strains is valuable from an epidemiological and control point of view.

Acknowledgment

The author is pleased to thank Directorate of Sulaimani slaughter house and Sulaimani Scientific Hospital for their cooperation during sample collection.

References

- Abdullah, A. M. (2010). Epidemiological, Comparative Enzymatic and Total Protein content of hydatid cyst of Ecchinococcus granulosus isolated from Sheep and Goats in Duhok province, Kurdistan Region of Iraq. M.Sc. Thesis, College of Education, Univ.of Duhok.
- Almeida, F.; Oliveira, F.; Neves, R.; Siqueira, N. (2015). Morphometric characteristics of the metacestode Echinococcus vogeli Rausch & Bernstein, 1972 in human infections from the northern region of Brazil. 480–486. doi: 10.1017/S0022149X14000376
- Antonio, M., and Tselentis, Y., (1993). Studies on Echinococcus granulosus using the scanning electron microscope. II. The hooks. Parasitology Research, vol.79, pp.543-546.
- Eckert, J.; Gemmell, M. A.; Meslin, F. X.; Pawlowski, Z. (2002). WHO / OIE Manual on Echinococcosis in humans and animals: apublic health problem of global concern. Paris: Office International des. Epizooties. Pp: 225.
- Hama, A.A.; Mero, W. S., and Jubrael, J.M. S., (2012).
 Molecular characterization of Echinococcus graulosus First report of sheep strain in Kurdistan Iraq. Second International Conference on Echological, Environment al and Biological Sciences (EEBS 2012) Bali (Indonesia).
- Hama, A. A.; Hassan, Z.I.; Mero, W.M.; Interisano, M.; Boufana, B., and Casulli, A. (2015) Epidemiology : Open Access a Morphologically Unusual Echinococcus granulosus (G1 Genotype) Cyst in a Cow from Kurdistan - Iraq. 2–4. doi: 10.4172/2161-1165.S2-005
- Harandi, M. F.; Hobbs, R. P.; Adams, P. J.; Mobedi, I.; Morgan-Ryan, U. M., and Thompson, R. C. A. (2002). Molecular and morphological characterization of Echinococcus granulosus of human and animal origin in Iran. J.Parasitol., 125:367–373.
- Hobbs, R. P.; Lymbery, A. J., and Thompson, R. C. A. (1990). Rostella hook characters of Echinococcus granulosus (Batsch, 1786) from natural and experimental Australian hosts, and its implications for strain recognition. Parasitology 101: 273-281.
- Kumaratilake, L.M., and Thompson, R. C. A. (1983). A comparison of Echinococcus granulosus from

different geographical areas of Australia using secondary cyst development in mice. Int. J. Parasitol., 13:509-515.

- Latif, A. A.; Tanveer A.; Maqbool, A.; Siddiqi N.; Kyaw-Tanner, M., and Traub, R. J. (2010). Morphological and molecular characterisation of Echinococcus granulosus in livestock and humans in Punjab, Pakistan. J. Vet. Parasitol., 170: 44-49.
- Lymbery, A. J., (1998). Combining data from morphological traits and genetic markers to determine transmission cycles in the tape worm, Echinococcus granulosus. Parasitology 117 (Pt 2:185–92.
- Magid, N., (2008). Prevalence of hydatid cyst among slaughter animal in Duhok province, M.Sc. Thesis, College of Veterinary Medicine, Univ. of Duhok.
- Markell, E. K.; John, D.T., and Krotoski, W.A. (1999). Medical Parasitology. 8th ed. W. B. Saunder Company. Pp: 253-261.
- Mero, W.M.S.; Jubrael, J. M.S.; Hama, A.A., (2013). Prevalence of Hydatid Disease among Slaughtered Animals in Slemani Province / Kurdistan- Zakho University Jornal.
- Rahimi, H. R.; Kia, E. B.; Mirhendi, S. H.; Talebi, A.; Fasihi, H. M.; Jalali-zand N., and Rokni, M. F.(2007). A new primer pair in ITS1 region for molecular studies on Echinococcus granulosus. J. Public, Health. 36: 45–49.
- Rinaldi, L.; Maurelli, M. P.; Capuano, F.; Perugini, A. G.; Veneziano, V., and Cringoli, S. (2008).
 Molecular update and cystic echinococcosis in cattle and water Baffaloes of southern Italy. J. Blackwell verlag. Zoonosis, public. Health. 55:119-123.
- Rood, K. A., and Kelly, J. (2009). Prevention of Hydatid Disease. Anim. Health., 1: 1-7.
- Sanchez, E.; Caceres, O.; Naquira, C.; Garcia, D.; Patino, G.; Silvia, H.; Volotao, A. C., and Fernandes, O. (2010). Molecular characterization of Echinococcus granulosus from Peru by sequencing of the mitochondrial cytochrome oxidase subunit one gene. Res. Dev. J., 105(6): 806-810.
- Satoskar, A. R.; Simon, G. L.; Hotez, P. J., and Tsuji, M. (2009). Medical parasitology, Landes Bioscience, Texas. Pp: 320.
- Sweatman, G. K., and williams, R. J., (1963). Comparative studies on the biology and morphology of Echinococcus granulosus from domestic livestock, moose, and reindeer. Parasitology 53: 339-390.
- WHO, (2006). The control of neglected zoonotic diseases. Meeting with the participation of FAO and OIE. Geneva.